

Photographs of Normal Newborn and Newborn Diseases



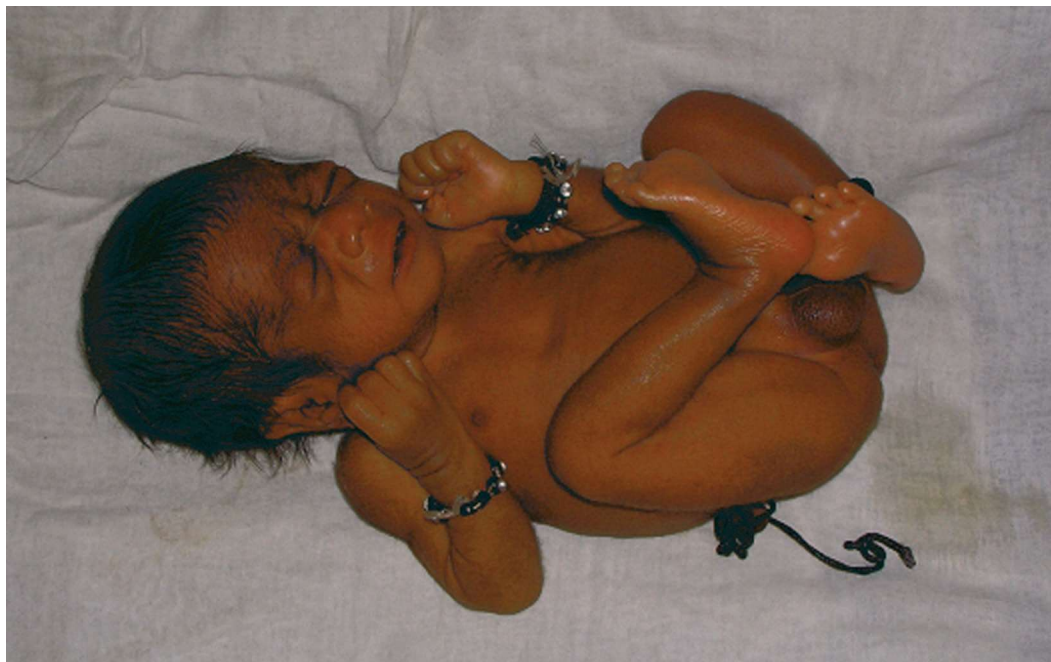

Normal baby, flexed limbs



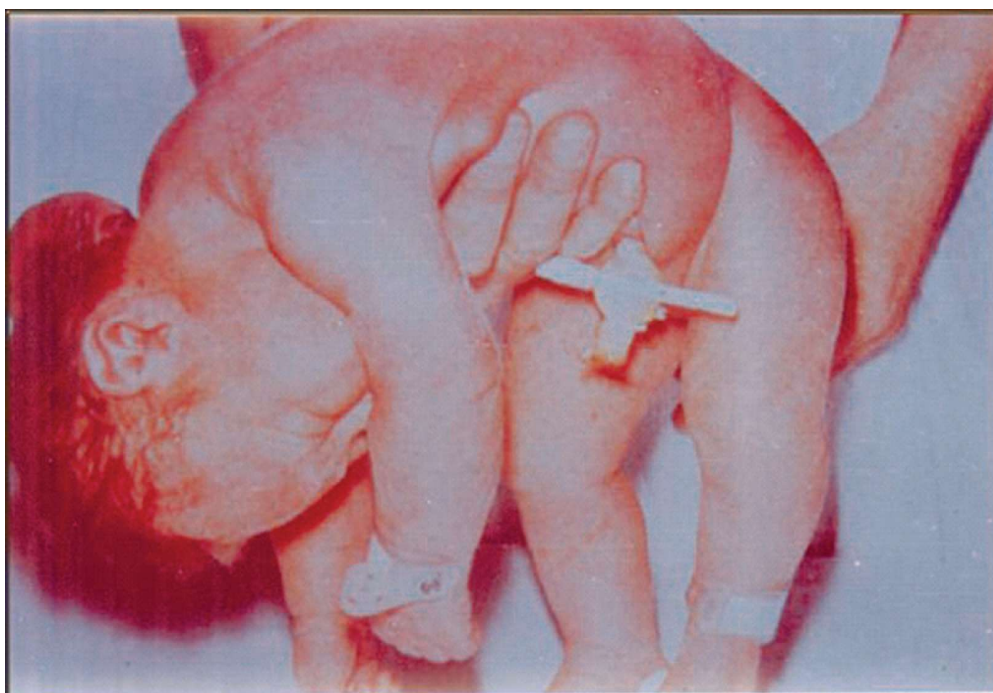

Loose limbs (hypotonic baby)



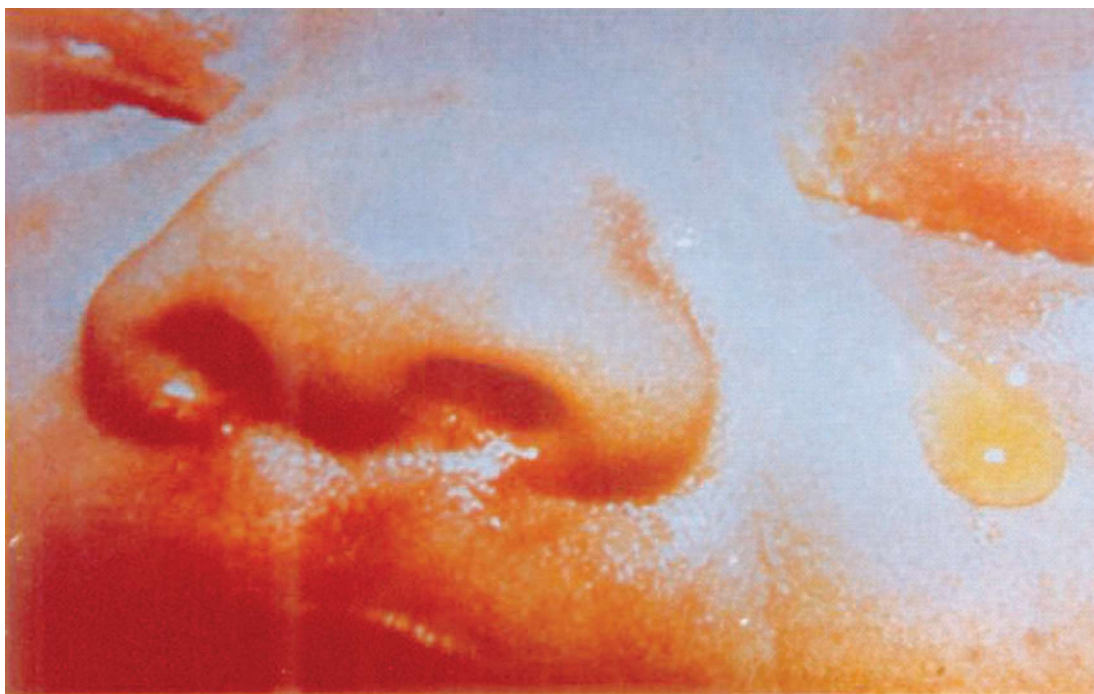

Pus, purulent water in eyes



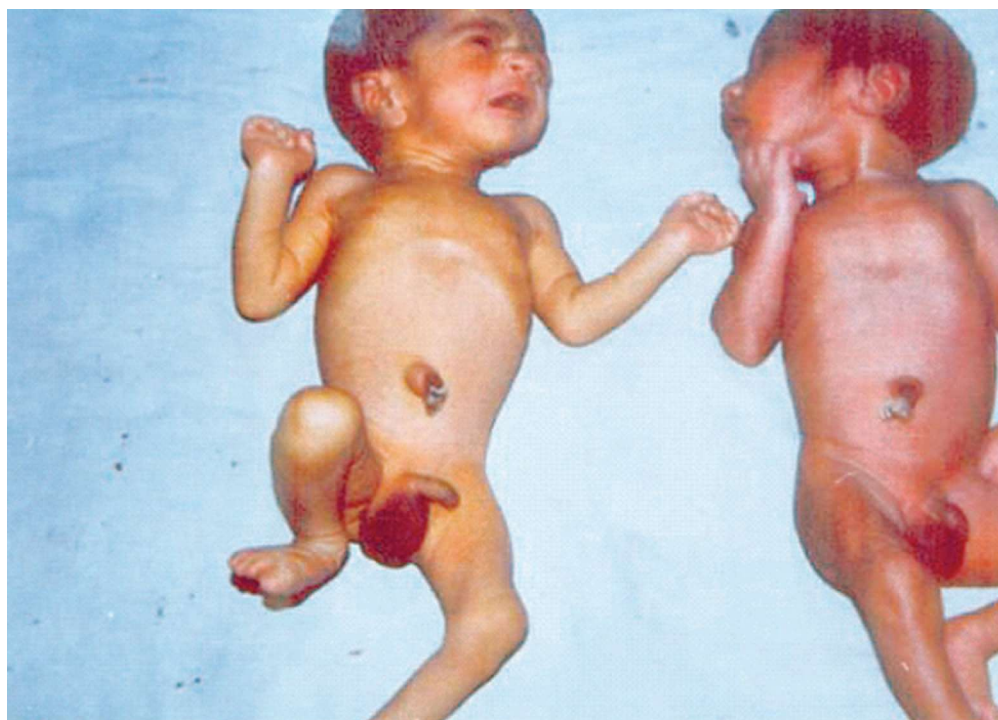

Baby with jaundice

Normal baby



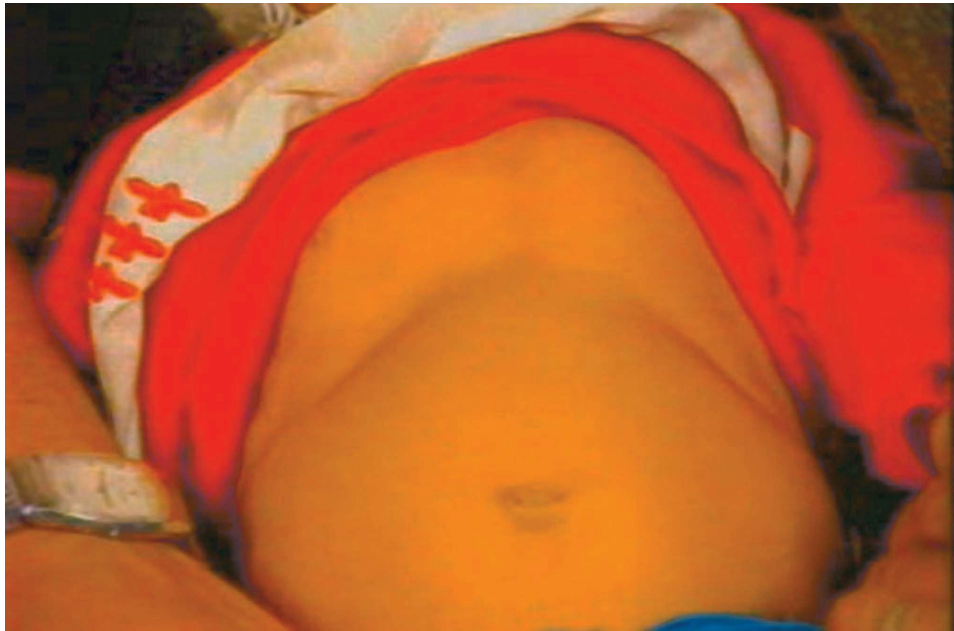

Chest in-drawing, front view



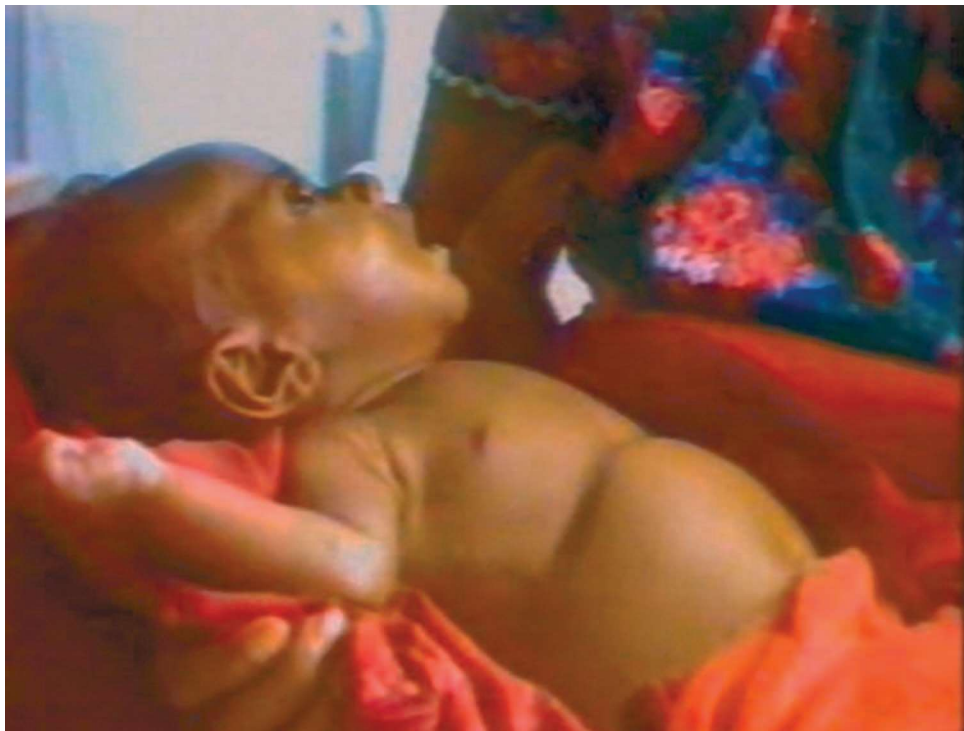

Chest in-drawing, side view



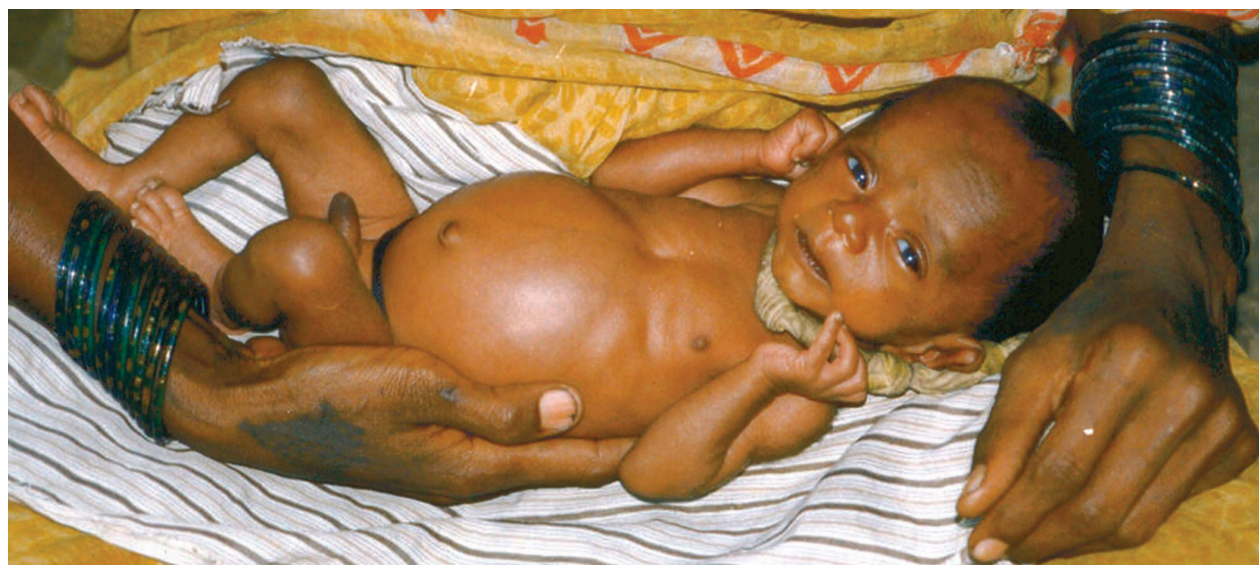

Distended abdomen



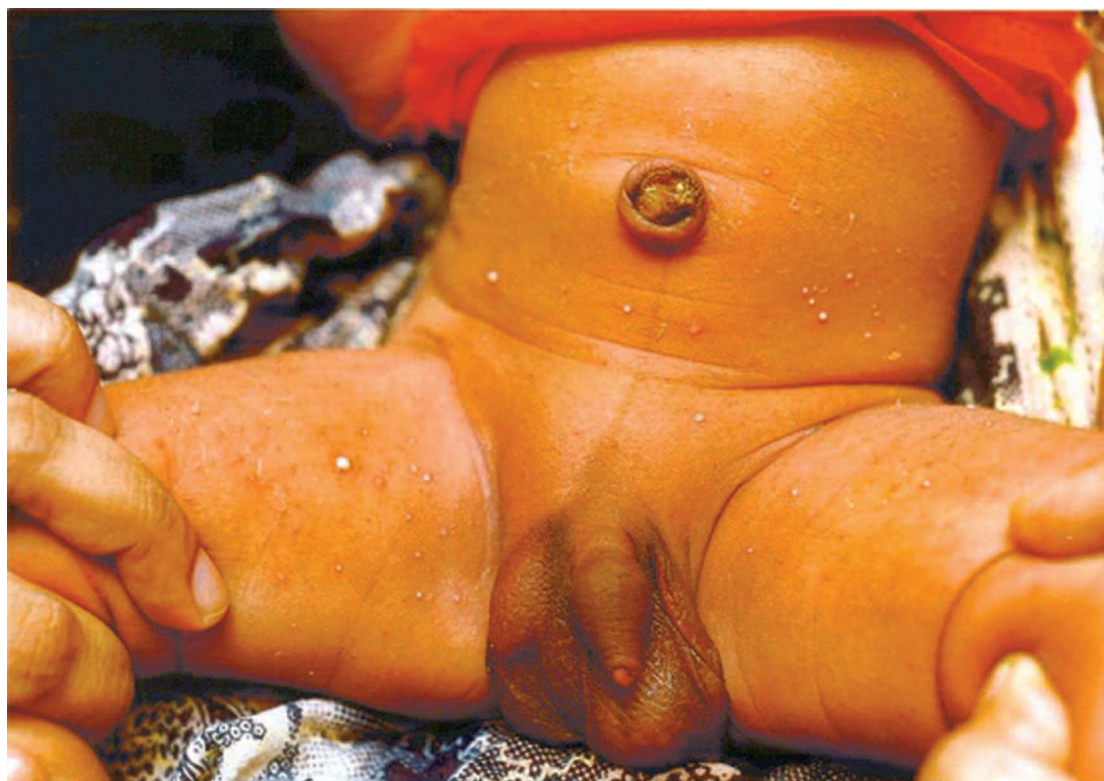

Pus filled pustules on skin



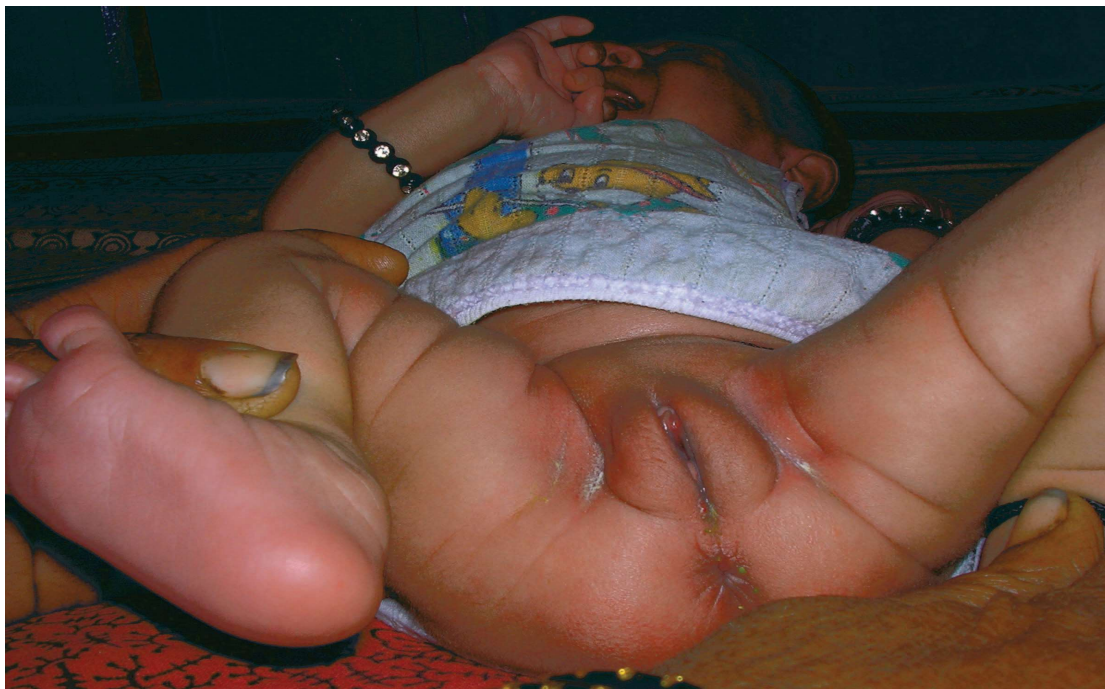

Cracks or redness in skin fold



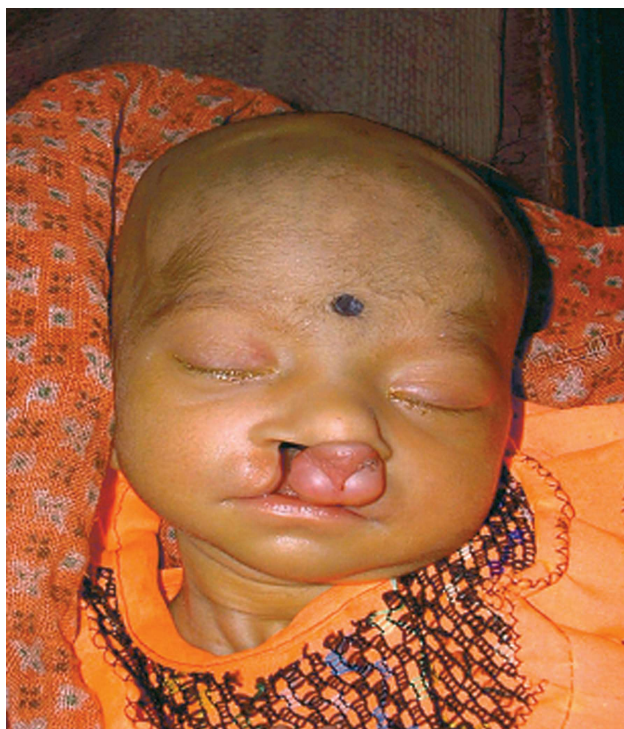

Cleft lip



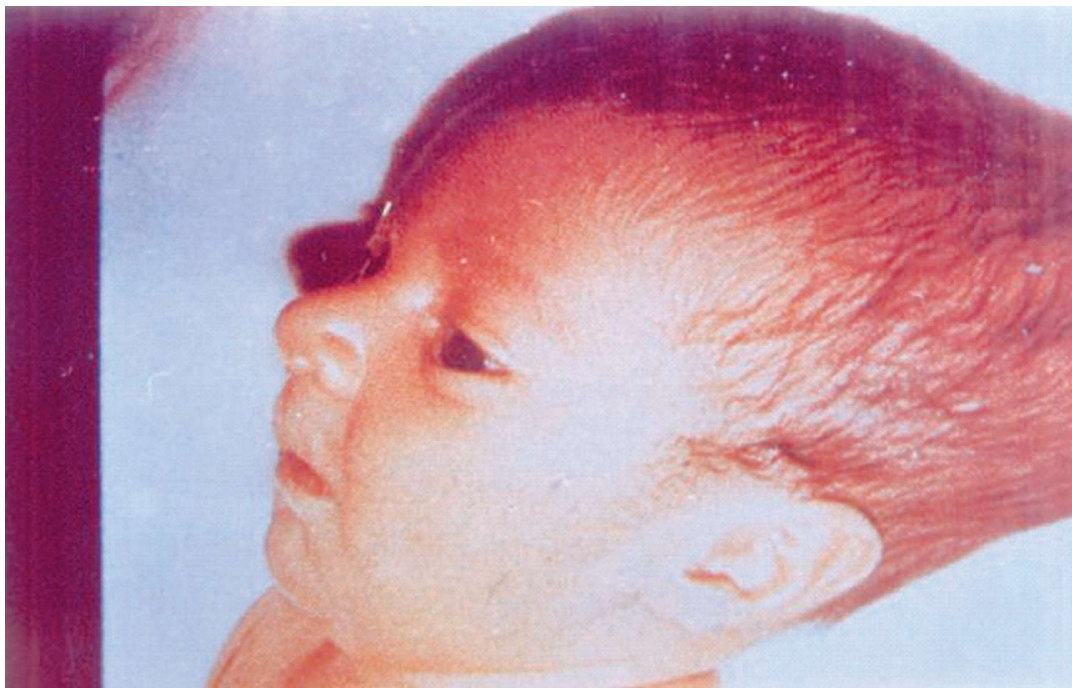

Bump on head (caput)



Deformed limbs (club foot)